

EXHIBIT 1-5

NO. 2021-CCL-00597

HUGO MEDELLIN	§	IN THE COUNTY COURT AT LAW
<i>Plaintiff,</i>	§	
	§	
V.	§	NO. 3
	§	
ARION MORSHEDIAN and	§	
SPACE EXPLORATION	§	
TECHNOLOGIES CORP.	§	
<i>Defendants.</i>	§	CAMERON COUNTY, TEXAS

PLAINTIFF'S NOTICE OF FILING AFFIDAVITS

NOW COMES Plaintiff Hugo Medellin and hereby gives notice to the Honorable Court and all counsel of record that the following affidavits are being filed pursuant to the Texas Rules of Evidence and the Texas Civil Practice and Remedies Code. Further notice is given to the parties that the attached records to the following affidavits are available for inspection and copying.

The following is attached hereto:

1. Exhibit A: Affidavit of Andres Rangel as custodian of records Advanced Urgent Care of Brownsville for reasonable and necessary services provided to Hugo Medellin with itemized statements and records attached.

Respectfully Submitted,
BEGUM LAW GROUP

/s/ Mario A. Cisneros
Mario A. Cisneros
Texas Bar No. 24031469
2401 Wildflower Dr., Ste B
Brownsville, Texas 78526
Tel. (956) 982-1800
Fax. (956) 982-8602
Email: mcisneros@texaslegalgroup.com
ATTORNEY FOR PLAINTIFF

For e-service purposes, send documents to
BrownsvilleLegal@begumlawgroup.com.

CERTIFICATE OF SERVICE

I certify that on November 2, 2021, a true and correct copy of *Plaintiff's Notice of Filing Affidavits* was served on the following by the method listed below:

Via E-Service: Michelle.Pector@morganlewis.com

Michelle D. Pector
State Bar No. 24027726
Morgan, Lewis & Bockius LLP
1000 Louisiana, Suite 4000
Houston, Texas 77002
Tel. (713) 890-5000
Fax. (713) 890-5001
Attorney for Defendants

Via E-Service: doliveira@roflp.com

David Oliveira
State Bar No. 15254675
Roerig, Oliveira & Fisher, LLP
10225 N. 10th Street
McAllen, Texas 78504
Tel. (956) 393-6300
Fax. (956) 386-1625
Attorney for Defendants

/s/ *Mario A. Cisneros*
Mario A. Cisneros

Exhibit “A”

BILLING AFFIDAVIT

Records Pertaining To: Medellin Hugo
DOB: 10-30-1987
DOI: 6-4-2021

Any and all billing records including, but not limited to, any and all itemized billing statements, ledger cards and/or sheets, insurance claims, and any type of documents contained in your files regarding charges incurred pertaining to the examination and/or treatment of the patient

Before me, the undersigned authority, personally appeared Andres Rangel, who, being by me duly sworn, deposed as follows:
(Custodian of Records)

My name is Andres Rangel. I am over eighteen (18) years of age, of sound mind, capable of making this affidavit, and personally acquainted with the facts herein stated:

I am the Custodian of Records for: Advanced Urgent Care of Brownsville

Attached to this affidavit are records that provide an itemized statement of the service[s] and the charge[s] for the service[s] that this facility provided to the above-named person from 6-13-2021 to 6-13-2021. The attached records are kept in the regular course of business. The information contained in the records was transmitted to me in the regular course of business or by an employee or representative of this facility who had personal knowledge of the information. The records were made at or near the time or reasonably soon after the time that the service was provided. The records are an exact duplicate of the original.

For the service[s] provided, the paid amount 0 and the outstanding amount 38,000.00 total 38,000.00 as the amount the provider was/is legally entitled to recover. The service provided was necessary and the amount charged for the service was reasonable at the time and place that the service was provided.

Andres Rangel
AFFIANT (Custodian of Records)

Sworn to and subscribed before me on the 01 day of July, 2021.



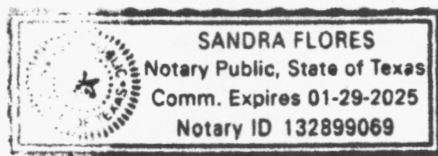

[Signature]
NOTARY PUBLIC

THIS IS A STATEMENT OF SERVICES RENDERED BY PHYSICIAN(S)
WHO ARE MEMBERS OF:

ADVANCED URGENT CARE OF BROWNSVILLE
1460 N EXPY
BROWNSVILLE, TX 78521-1457
956-405-3770

PATIENT NAME

MEDELLIN, HUGO

BILL DATE

ACCOUNT NO.

AMOUNT PAID

Jul 01, 2021

23477

MEDELLIN, HUGO

33229 LONG HORN LN

LOS FRESNOS TX 78566-5062

This is a statement for professional services rendered by your physician. You may receive a separate bill from the hospital for its services.

DATE OF SERVICE	DESCRIPTION OF SERVICE	CHARGES	PMT/ADJ/ WITHHELD	AMOUNT
Jun 13, 2021	Claim:28204, Provider: EMMANUEL MARTINEZ, PA			
Jun 13, 2021	85025 COMPLETE CBC W/AUTO DIFF WBC	\$1,000.00		
Jun 13, 2021	80053 COMPREHEN METABOLIC PANEL	\$1,000.00		
Jun 13, 2021	36415 VENIPUNCT, ROUTINE*	\$500.00		
Jun 13, 2021	81005 URINALYSIS	\$1,000.00		
Jun 13, 2021	99205 Office Visit, New Pt., Level 5	\$7,000.00		
Jun 13, 2021	70450 CT HEAD/BRAIN W/O DYE	\$6,000.00		
Jun 13, 2021	72125 CT NECK SPINE W/O DYE	\$6,000.00		
Jun 13, 2021	72131 CT LUMBAR SPINE W/O DYE	\$6,000.00		
Jun 13, 2021	71250 CT THORAX W/O DYE	\$6,000.00		
Jun 13, 2021	3008F BODY MASS INDEX DOCD	\$1,000.00		
Jun 13, 2021	G8427 DOC MEDS VERIFIED W/PT OR RE	\$500.00		
Jun 13, 2021	99173 VISUAL ACUITY SCREEN	\$1,000.00		
Jun 13, 2021	73030 X-RAY EXAM OF SHOULDER	\$1,000.00		
Jul 01, 2021	Your Balance Due On These Services			
	Your Balance Due On These Services...			\$38,000.00

DATE

Jul 01, 2021

PATIENT NAME

MEDELLIN, HUGO

ACCOUNT NO.

23477

PAY THIS

AMOUNT

\$38,000.00

MAKE CHECK PAYABLE TO :

MEDICAL RECORDS AFFIDAVIT

Records Pertaining To: Medellin Hugo
DOB: 10-30-1987
DOI: 6-4-2021

Any and all medical records from the date of incident to the present, including, but not limited to, any and all reports, notes, tests, test results, diagnoses, prognoses, office records, clinic records, therapy records, patient information sheets, any other type of record or data that is produces, recorded, or preserved on film or transparencies or that is magnetically or electronically recorded.

Before me, the undersigned authority, personally appeared Andres Rangel who, being by me duly sworn, deposed as follows:

I am of sound mind, capable of making this affidavit, and personally acquainted with the facts herein stated:

I am a custodian of records for Advanced Urgent care of Brownsville. Attached to this affidavit are 12 pages of records of the services provided from 6-13-2021 to 6-13-2021. The attached records are a part of this affidavit.

The attached records are kept in the regular course of business and it was in the regular course of business for an employee or representative with knowledge of the service[s] provided to make the record or to transmit information to be included in the record. The records were made in the regular course of business at or near the time or reasonably soon after the time the service[s] was provided. The records are a copy of the original.

Andres Rangel

AFFIANT (Custodian of Records)

Sworn to and subscribed before me on the 01 day of July, 2021.



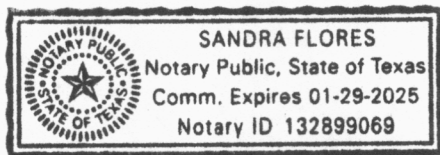

[Signature]

NOTARY PUBLIC

MEDELLIN, HUGO DOB: 10/30/1987 (33 yo M) Acc No. 23477 DOS: 06/13/2021



MEDELLIN, HUGO

33 Y old Male, DOB: 10/30/1987

Account Number: 23477

33229 LONG HORN LN, LOS FRESNOS, TX-78566-5062

Home: 956-312-2340

Appointment Facility: ADVANCED URGENT CARE OF BROWNSVILLE

06/13/2021

Progress Notes: EMMANUEL MARTINEZ, PA

Review of Systems

General/Constitutional:

Patient denies chills, fever, headache, night sweats.

Ophthalmologic:

Patient denies double vision, blurry vision, change in vision, diminished visual acuity.

ENT:

Patient denies difficulty in swallowing, decreased sense of smell.

Respiratory:

Patient denies hemoptysis, shortness of breath, shortness of breath at rest, shortness of breath with exertion.

Cardiovascular:

Patient denies chest pain, chest pain at rest, dizziness.

Gastrointestinal:

Patient denies abdominal pain, diarrhea, rectal bleeding.

Hematology:

Patient denies bleed easily, dizziness, easy bruising.

Neurologic:

Patient denies balance difficulty, difficulty speaking, dizziness, headache, gait abnormality.

Reason for Appointment

1. MVA-ME/LP

History of Present Illness

Constitutional:

Patient is a healthy 33-year-old male with no past medical history coming into the clinic due to being in a motor vehicle accident a few days prior to arrival. Patient reports he was driving down the road when another vehicle rear-ended the vehicle he was in caused him to lose control of his vehicle and crashed into the car in front of him. Patient reports he was wearing a seatbelt airbags deployed the vehicle did not roll over. Patient does not remember if he hit his head or not but he denies losing consciousness. Patient reports that since the injury has been having left shoulder pain neck pain lower back pain palpitations. Reports that his left shoulder neck and lower back pain are all 8 out of 10 worse with movement better with rest. Patient reports that pain makes it difficult for him to do his activities of daily living. Patient denies having any abdominal pain nausea vomiting blood in stool or urine or having any episodes of emesis. Patient reports he came into the clinic due to being concerned due to his pain not getting better per day want to go to the ER due to the pandemic. No other symptoms reported to me by the patient at this time.

Examination

General Examination:

GENERAL APPEARANCE: normal, alert, pleasant, in no acute distress, uncomfortable due to pain.

HEAD: atraumatic, no scalp lesions.

EYES: extraocular movement intact (EOMI), pupils equal, round, reactive to light and accommodation.

EARS: tympanic membrane intact, clear.

NOSE: no lesions, no deformity.

ORAL CAVITY: mucosa moist, good dentition.

THROAT: no erythema, no exudate.

NECK/THYROID: no lymphadenopathy. no thyroid nodules. no thyromegaly.

HEART: S1, S2 normal, regular rate and rhythm, no murmurs.

LUNGS: clear to auscultation bilaterally.

ABDOMEN: soft, nontender, nondistended, no hernias present, no guarding or rigidity.

BACK: lumbar examination reveals no gross deformity, not hematoma, no step off. there is tenderness to palpation to lumbar spine at vertebral

MEDELLIN, HUGO DOB: 10/30/1987 (33 yo M) Acc No. 23477 DOS: 06/13/2021

process and paraspinal muscles with spasm noted. Range of Motion is limited to 85% of full capacity in Flexion, extension, lateral bending and lateral rotation as pain is provoked..

MUSCULOSKELETAL: Cervical spine examination reveals no gross deformity no step off, no hematoma. There is point tenderness to vertebral process with a positive jump sign elicited. There is also tenderness to bilateral paraspinal muscles with spasm noted. Range of motion is limited to 80 % of full capacity as pain is provoked., __.

EXTREMITIES: Limited range of motion to left shoulder with internal and external rotation due to pain__.

PERIPHERAL PULSES: 2+ throughout.

NEUROLOGIC: alert and oriented , cerebellar function normal , cooperative with exam , cranial nerves 2-12 grossly intact , deep tendon reflexes 2+ symmetrical , gait normal.

PSYCH: cooperative with exam , good eye contact , alert, oriented.

Assessments

1. Encounter for examination following motor vehicle collision (MVC) - Z04.1 (Primary)
2. Traumatic brain injury, without loss of consciousness, initial encounter - S06.9X0A
3. Spine pain, cervical - M54.2
4. Spine pain, lumbar - M54.5
5. Palpitations - R00.2
6. Injury of left rotator cuff, initial encounter - S46.002A
7. Sprain of left shoulder, unspecified shoulder sprain type, initial encounter - S43.402A

Treatment

1. Encounter for examination following motor vehicle collision (MVC)

Start Cyclobenzaprine HCl Tablet, 10 MG, 1 tablet at bedtime as needed, Orally, Once a day, 14 day(s), 14 Tablet, Refills 0

Start Acetaminophen Capsule, 500 MG, 2 capsule as needed, Orally, every 8 hrs, 14 days, 84 Capsule, Refills 0

LAB: cbc

LAB: CMP

LAB: UA

IMAGING: CT C-SPINE W/O

IMAGING: CT HEAD W/O

PROCEDURE: BMI

PROCEDURE: VISUAL ACUITY

PROCEDURE: MEDICATION REVIEW

Referral To:Chiropractor

Reason:please evaluate and treat pt for pain for 2 weeks or longer if needed

2. Traumatic brain injury, without loss of consciousness, initial encounter

IMAGING: CT HEAD W/O

Referral To:Chiropractor

Reason:please evaluate and treat pt for pain for 2 weeks or longer if needed

MEDELLIN, HUGO DOB: 10/30/1987 (33 yo M) Acc No. 23477 DOS: 06/13/2021

3. Spine pain, cervical

IMAGING: CT C-SPINE W/O

Referral To:Chiropractor

Reason:please evaluate and treat pt for pain for 2 weeks or longer if needed

4. Spine pain, lumbar

IMAGING: CT L - SPINE W/O

Referral To:Chiropractor

Reason:please evaluate and treat pt for pain for 2 weeks or longer if needed

5. Palpitations

IMAGING: CT CHEST W/O

Referral To:Chiropractor

Reason:please evaluate and treat pt for pain for 2 weeks or longer if needed

6. Injury of left rotator cuff, initial encounter

IMAGING: XRAY SHOULDER L

Referral To:Chiropractor

Reason:please evaluate and treat pt for pain for 2 weeks or longer if needed

7. Sprain of left shoulder, unspecified shoulder sprain type, initial encounter

IMAGING: XRAY SHOULDER L

Referral To:Chiropractor

Reason:please evaluate and treat pt for pain for 2 weeks or longer if needed

Visit Codes

99205 Office Visit, New Pt., Level 5.

Procedure Codes

85025 COMPLETE CBC W/AUTO DIFF WBC

80053 COMPREHEN METABOLIC PANEL

36415 VENIPUNCT, ROUTINE*

81005 URINALYSIS, Modifiers: QW

70450 CT HEAD/BRAIN W/O DYE, Modifiers: 26

72125 CT NECK SPINE W/O DYE, Modifiers: 26

72131 CT LUMBAR SPINE W/O DYE, Modifiers: 26

71250 CT THORAX W/O DYE, Modifiers: 26

73030 X-RAY EXAM OF SHOULDER, Modifiers: 26

3008F BODY MASS INDEX DOCD

G8427 DOC MEDS VERIFIED W/PT OR RE

99173 VISUAL ACUITY SCREEN

Follow Up

as needed

MEDELLIN, HUGO DOB: 10/30/1987 (33 yo M) Acc No. 23477 DOS: 06/13/2021



Electronically signed by EMMANUEL MARTINEZ, PA-C on
06/13/2021 at 02:00 PM CDT

Sign off status: Completed

ADVANCED URGENT CARE OF BROWNSVILLE
1460 N EXPY
BROWNSVILLE, TX 78521-1457
Tel: 956-405-3770
Fax: 956-405-3767

Progress Note: EMMANUEL MARTINEZ, PA 06/13/2021

Note generated by eClinicalWorks EMR/PM Software (www.eClinicalWorks.com)

Advanced Urgent Care of Brownsville

1460 N Expressway 83/77, Suite A, Brownsville, TX 78520 | TEL: (956) 405-3770 | FAX: (956) 405-3767

Name: MEDELLIN, HUGO

DOB: 10/30/87

MRN: A23477

Date: Jun 13, 2021 11:10:58 AM CDT

Gender: M

Referring Physician: EMMANUEL MARTINEZ, PA

EXAM: CT BRAIN WITHOUT IV CONTRAST

History: MVA

TECHNIQUE: Axial CT images of the brain were obtained without IV contrast administration. Multiplanar reconstructions. The protocol utilizes one or more of the following dose reduction techniques: automated exposure control, adjustment of mA and/or kV according to patient size, and/or use of iterative reconstruction technique.

COMPARISON: None available.

FINDINGS:

BRAIN PARENCHYMA: There is preservation of the gray/white matter interface. Posterior fossa structures are unremarkable.

CSF SPACES: Appropriate for age. There is no hydrocephalus.

INTRACRANIAL HEMORRHAGE: None

MASS EFFECT: None.

CALVARIUM: No discrete lytic or blastic abnormalities observed.

PARANASAL SINUSES AND MASTOID AIR CELLS: Clear.

ORBITS: Both globes, extraocular muscles and retrobulbar fat appear unremarkable.

IMPRESSION:

No evidence of acute intracranial abnormalities. Unremarkable non-contrast CT brain.

Signed By: Susan Fan, MD | Board Certified Radiologist | Jun 13, 2021 12:51:57 PM CDT



Advanced Urgent Care of Brownsville

1460 N Expressway 83/77, Suite A, Brownsville, TX 78520 | TEL: (956) 405-3770 | FAX: (956) 405-3767

Name: MEDELLIN, HUGO

MRN: A23477

Gender: M

DOB: 10/30/87

Date: Jun 13, 2021 11:14:19 AM CDT

Referring Physician: EMMANUEL MARTINEZ, PA

EXAM: CT CERVICAL SPINE WITHOUT IV CONTRAST

History: MVA

TECHNIQUE: Axial CT images of the cervical spine were obtained without IV contrast administration. Multiplanar reconstructions. The protocol utilizes one or more of the following dose reduction techniques: automated exposure control, adjustment of mA and/or kV according to patient size, and/or use of iterative reconstruction technique.

COMPARISON: None available.

FINDINGS:

VERTEBRAE: No fracture. No discrete lytic or blastic abnormality observed.

VERTEBRAL ALIGNMENT: Normal, including the craniocervical junction and cervicothoracic junction. There is preservation of the normal cervical lordosis.

DISCS: Disc heights are preserved.

NECK SOFT TISSUES: No prevertebral soft tissue swelling. There is no cervical adenopathy.

LUNG APICES: Clear.

IMPRESSION:

No evidence of cervical spinal fracture or spondylolisthesis.

Signed By: Susan Fan, MD | Board Certified Radiologist | Jun 13, 2021 12:56:01 PM CDT



Advanced Urgent Care of Brownsville

1460 N Expressway 83/77, Suite A, Brownsville, TX 78520 | TEL: (956) 405-3770 | FAX: (956) 405-3767

Name: MEDELLIN, HUGO

DOB: 10/30/87

MRN: A23477

Date: Jun 13, 2021 11:44:51 AM CDT

Gender: M

Referring Physician: EMMANUEL MARTINEZ, PA

EXAM: CR LEFT SHOULDER, 3 VIEWS

History: Left shoulder pain, MVA.

Technique: 3 views of the left shoulder.

Comparison: None available.

FINDINGS:

Bones: No fracture or subluxation. No sclerotic or destructive changes observed.

Joints: Preservation of the joint space. Articular surfaces are unremarkable.

Soft tissues: Unremarkable.

Included chest: Unremarkable.

IMPRESSION:

No acute osseous abnormality. Unremarkable views of the left shoulder.

Signed By: Susan Fan, MD | Board Certified Radiologist | Jun 13, 2021 12:50:50 PM CDT



Advanced Urgent Care of Brownsville

1460 N Expressway 83/77, Suite A, Brownsville, TX 78520 | TEL: (956) 405-3770 | FAX: (956) 405-3767

Name: MEDELLIN, HUGO

MRN: A23477

Gender: M

DOB: 10/30/87

Date: Jun 13, 2021 11:21:00 AM CDT

Referring Physician: EMMANUEL MARTINEZ, PA

EXAM: CT CHEST WITHOUT IV CONTRAST

HISTORY: MVA

TECHNIQUE: Axial CT images of the chest were obtained without IV contrast administration. Multiplanar reconstructions. The protocol utilizes one or more of the following dose reduction techniques: automated exposure control, adjustment of mA and/or kV according to patient size, and/or use of iterative reconstruction technique.

COMPARISON: None available.

FINDINGS:

LUNGS AND LARGE AIRWAYS: Clear. No ground-glass opacities or consolidation is seen.

PLEURA: Unremarkable. No pleural effusion or thickening.

HEART AND PERICARDIUM: Heart size is normal. There is no pericardial effusion.

VESSELS: The thoracic aorta is nondilated. The pulmonary trunk is also of normal size.

MEDIASTIUM AND HILA: There is no mediastinal or hilar adenopathy. The esophagus is collapsed. There is no hiatal hernia.

SOFT TISSUES: Included thyroid gland is unremarkable. There is no axillary, supraclavicular, or lower cervical adenopathy.

BONES: No suspicious lytic or blastic abnormality observed.

UPPER ABDOMEN: Fatty infiltration of the liver. Contracted gallbladder.

IMPRESSION:

Unremarkable non-contrast CT chest.

Fatty infiltration of the liver.

Signed By: Susan Fan, MD | Board Certified Radiologist | Jun 13, 2021 12:57:41 PM CDT

QI&I

Advanced Urgent Care of Brownsville

1460 N Expressway 83/77, Suite A, Brownsville, TX 78520 | TEL: (956) 405-3770 | FAX: (956) 405-3767

Name: MEDELLIN, HUGO

DOB: 10/30/87

MRN: A23477

Date: Jun 13, 2021 11:24:24 AM CDT

Gender: M

Referring Physician: EMMANUEL MARTINEZ, PA

EXAM: CT LUMBAR SPINE WITHOUT IV CONTRAST

HISTORY: MVA

TECHNIQUE: Axial CT images of the lumbar spine were obtained without IV contrast administration. Multiplanar reconstructions. The protocol utilizes one or more of the following dose reduction techniques: automated exposure control, adjustment of mA and/or kV according to patient size, and/or use of iterative reconstruction technique.

COMPARISON: None available.

FINDINGS:

VERTEBRAE: No fracture. No discrete lytic or blastic abnormality observed.

VERTEBRAL ALIGNMENT: No spondylolisthesis. There is preservation of the normal lumbar lordosis.

DISCS: Disc heights are preserved. A 2 mm right paracentral and right lateral disc herniation results in moderate narrowing of the right neural foramen and contact with the right S1 nerve root.

INCLUDED RETROPERITONEUM: Abdominal aorta is not dilated. There is no retroperitoneal adenopathy.

IMPRESSION:

No evidence of lumbar spinal fracture or spondylolisthesis.

Right-sided disc herniation at L5-S1 narrowing the right neural foramen and contacting the right S1 nerve root.

Signed By: Susan Fan, MD | Board Certified Radiologist | Jun 13, 2021 12:54:31 PM CDT



Medellin, Hugo

ID: 23477

10/30/1987
33 Years

Male

06/13/2021 11:17:09

advanced urgent care

brownsvillr

Location:

Order Number:

Visit:

Indication:

Medication 1:

Medication 2:

Medication 3:

Room:

71 bpm

-- / -- mmHg

Technician: alondra

Ordering Ph:

Referring Ph:

Attending Ph:

QRS : 94 ms Normal sinus rhythm
QT / QTcBaz : 370 / 402 ms Normal ECG
PR : 134 ms
P : 78 ms
RR / PP : 848 / 845 ms
P / QRS / T : 31 / 15 / 3 degrees



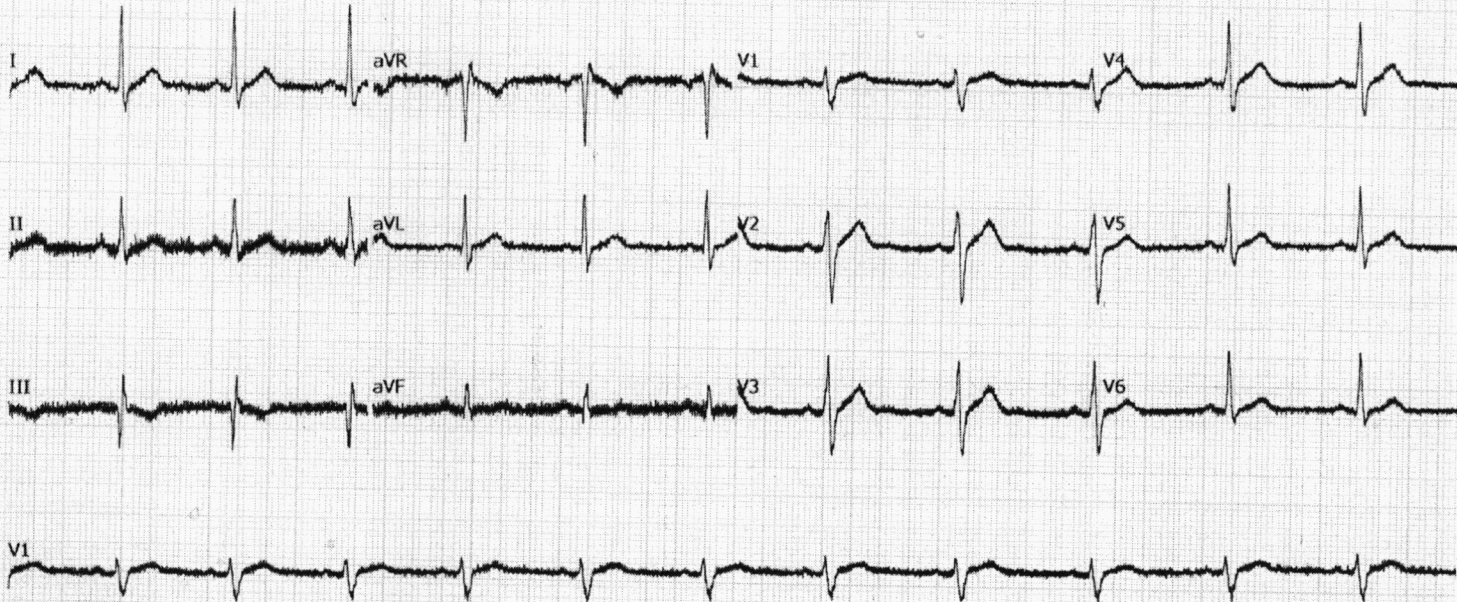

25 mm/s 10 mm/mV

ADS 0.56-150 Hz 50 Hz

Unconfirmed

4x2.5x3_25_R1 1/



ADVANCED URGENT CARE

OF BROWNSVILLE

1460 N. Expressway 77/83
Brownsville, TX 78521

Phone: 956 405-3770

Fax: 956 405-3767

Lab Reports

Siemens
Clinitek Status®

Serial Number:

317321

Patient Name:

HUGO MEDELLIN

Patient ID:

10-30-87

Multistix® 10 SG

Test date 06-13-2021

Time 12:40PM

Operator ALONDRA

Test number 0826

Color Yellow

Clarity Clear

GLU Negative

BIL Negative

KET Negative

SG 1.020

BLO Negative

pH 6.5

PRO Negative

URO 0.2 E.U./dL

NIT Negative

LEU Negative

hCG	
H. pylori	
Strep A	
Mono	
Flu A	
Flu B	
RSV	

piccolo xpress

Comprehensive Metabolic

13 Jun 2021 10:59 AM

Sample Type: Patient

Patient ID: Hugo Medellin

Disc Lot Number: 1124BB7

Serial Number: 0000P26059

NA+	140	128-145	mmol/L
K+	4.1	3.6-5.1	mmol/L
tCO2	27	18-33	mmol/L
CL-	111 *	98-108	mmol/L
GLU	146 *	73-118	mg/dL
CA	9.5	8.0-10.3	mg/dL
BUN	15	7-22	mg/dL
CRE	1.0	0.6-1.2	mg/dL
ALP	104	42-141	U/L
ALT	33	10-47	U/L
AST	27	11-38	U/L
TBIL	0.6	0.2-1.6	mg/dL
ALB	3.7	3.3-5.5	g/dL
TP	7.4	6.4-8.1	g/dL

QC OK
HEM 0 LIP 2+ ICT 0

Siemens
Clinitek Status®

Serial Number:

317321

Patient Name:

HUGO MEDELLIN

Patient ID:

10-30-87

CLINITEK® Microalbumin 2

Test date 06-13-2021

Time 12:42PM

Operator ALONDRA

Test number 0827

Color Yellow

Clarity Clear

ALB 10 mg/L

CRE 200 mg/dL

A/C <30 mg/g

Normal

Printed Date/Time 06/13/2021 11:01

B590a

Operator ID 10-30-87
 Sample ID 23477
 Date/Time 06/13/2021 11:01
 Mode WB

WBC 7.9 [$\times 10^3/\mu\text{L}$]
 RBC 4 5.71 [$\times 10^6/\mu\text{L}$]
 HGB 15.8 [g/dL]
 HCT 47.3 [%]
 MCV 83.7 [fL]
 MCH 27.7 [pg]
 MCHC 33.1 [g/dL]
 PLT 232 [$\times 10^3/\mu\text{L}$]

LYM% 32.3 [%]
 M4D% 6.5 [%]
 NEUT% 60.2 [%]
 LYM# 2.6 [$\times 10^3/\mu\text{L}$]
 M4D# 0.5 [$\times 10^3/\mu\text{L}$]
 NEUT# 4.8 [$\times 10^3/\mu\text{L}$]

RDW-SD 42.0 [fL]
 RDW-CV 13.2 [%]
 MPV 10.2 [fL]

WBC



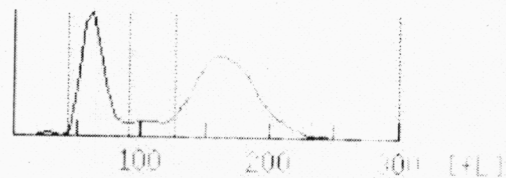

RBC



PLT

